



Orthopedic Foundation for Animals

2300 E Nifong Blvd, Columbia, MO 65201-3806

Phone: (573) 442-0418; Fax: (573)875-5073

www.ofa.org. A not-for-profit organization

Call Name:	RAISIN
Registered Name:	NORTHGATE'S RAIZIN THE BAR CHAMPION
Sex/Breed:	F PUG
Microchip/Tattoo:	956000011062767
Registration No:	KQ4213264
Date of Birth:	08/29/2022
Owner Name:	BRANDI BLACK
Co-owner Name:	
Owner Address:	PO BOX 516
City/State/Postal:	VALLEYVIEW AB T0H 3N0
Email:	owen81@telus.net
Telephone:	604-226-4784

I hereby certify that the animal examined is the animal described on this application, and understand that the results of this exam will be submitted by the examining ophthalmologist to the database for statistical gathering purposes. I understand that only passing results will be released to the public unless the initials of a registered owner or authorized agent appear in the authorization box below which permits the OFA to release non-passing results to the public. **I further understand that ALL results, both passing and non-passing, will be made available to ophthalmologists who may examine this dog at a future date.**

Signature of owner or authorized agent/representative

04/27/2024

Date of Exam (mm/dd/yyyy)

<input checked="" type="checkbox"/>	I DID verify the microchip/tattoo on this dog.
<input type="checkbox"/>	I DID NOT verify the microchip/tattoo on this dog.
<input type="checkbox"/>	NO MICROCHIP/TATTOO PRESENT

I certify that I have performed this ophthalmic examination using pharmacological mydriasis, ophthalmoscopy, and biomicroscopy.

KELLI COMBS RAMEY 393 04/27/2024

Signature/ACVO#/Date

Exam registration number:



24FZKJ

Companion Animal Eye Registry (CAER)

RIGHT EYE	GLOBE	LEFT EYE
<input type="checkbox"/>	microphthalmos	<input type="checkbox"/>
<input type="checkbox"/>	keratoconjunctivitis sicca	<input type="checkbox"/>
<input type="checkbox"/>	glaucoma	<input type="checkbox"/>
EYELIDS		
<input checked="" type="checkbox"/>	entropion	<input checked="" type="checkbox"/>
<input type="checkbox"/>	ectropion	<input type="checkbox"/>
<input type="checkbox"/>	distichiasis	<input type="checkbox"/>
<input type="checkbox"/>	ectopic cilia	<input type="checkbox"/>
<input type="checkbox"/>	imperforate lacrimal punctum	<input type="checkbox"/>
NICTITANS		
<input type="checkbox"/>	cartilage anomaly/eversion	<input type="checkbox"/>
<input type="checkbox"/>	gland prolapse	<input type="checkbox"/>
<input type="checkbox"/>	plasmoma/atypical pannus	<input type="checkbox"/>
CORNEA		
<input type="checkbox"/>	dystrophy — epithelial/stromal	<input type="checkbox"/>
<input type="checkbox"/>	dystrophy — endothelial	<input type="checkbox"/>
<input type="checkbox"/>	pannus	<input type="checkbox"/>
<input checked="" type="checkbox"/>	pigmentary keratitis/keratopathy	<input checked="" type="checkbox"/>
UVEA		
<input type="checkbox"/>	uveal cyst	<input type="checkbox"/>
<input type="checkbox"/>	iris coloboma	<input type="checkbox"/>
<input type="checkbox"/>	iris hypoplasia	<input type="checkbox"/>
<input type="checkbox"/>	iris sphincter dysplasia	<input type="checkbox"/>
<input type="checkbox"/>	pigmentary uveitis	<input type="checkbox"/>
<input type="checkbox"/>	uveal melanoma	<input type="checkbox"/>
LENS		
<input type="checkbox"/>	anterior cortex	<input type="checkbox"/>
<input type="checkbox"/>	posterior cortex	<input type="checkbox"/>
<input type="checkbox"/>	equatorial cortex	<input type="checkbox"/>
<input type="checkbox"/>	anterior sutures	<input type="checkbox"/>
<input type="checkbox"/>	posterior sutures	<input type="checkbox"/>
<input type="checkbox"/>	nucleus	<input type="checkbox"/>
<input type="checkbox"/>	capsular	<input type="checkbox"/>
<input type="checkbox"/>	generalized/complete	<input type="checkbox"/>
<input type="checkbox"/>	resorbing/hypermature	<input type="checkbox"/>
VITREOUS		
<input type="checkbox"/>	PHPV/PHTVL	<input type="checkbox"/>
<input type="checkbox"/>	persistent hyaloid artery	<input type="checkbox"/>
<input type="checkbox"/>	degeneration	<input type="checkbox"/>



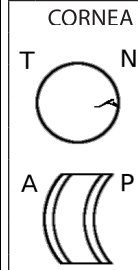

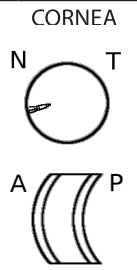

endothelial opacity/no strands

lens pigment foci/no strands

iris sheets

iris to cornea

iris to lens

iris to iris

free floating

single

multiple

iris to iris

iris to lens

iris to cornea

iris sheets

lens pigment foci/no strands

endothelial opacity/no strands

free floating

single

multiple



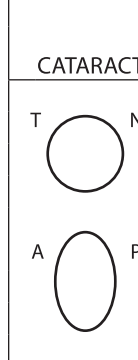

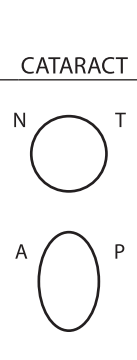

Significance Unknown/Suspect Not Inherited

posterior Y-suture tip opacities

subluxation/luxation

ant. chamber

synchysis

synchysis

ant. chamber

Ophthalmologist: **KELLI COMBS RAMEY, DVM, DACVO**

Clinic Name: **Calgary Animal Eye Care**

ACVO #: **393**

Phone:

RIGHT EYE	FUNDUS	LEFT EYE
<input type="checkbox"/>	retinal detachment	<input type="checkbox"/>
<input type="checkbox"/>	retinal atrophy—generalized	<input type="checkbox"/>
<input type="checkbox"/>	CMR/CMR-like retinopathy	<input type="checkbox"/>
<input type="checkbox"/>	other presumed inherited retinopathy	<input type="checkbox"/>
retinal dysplasia		
<input type="checkbox"/>	choroidal hypoplasia	<input type="checkbox"/>
<input type="checkbox"/>	coloboma	<input type="checkbox"/>
<input type="checkbox"/>	optic nerve coloboma	<input type="checkbox"/>
<input type="checkbox"/>	optic nerve hypoplasia	<input type="checkbox"/>
<input type="checkbox"/>	micropapilla	<input type="checkbox"/>
OTHER CONDITIONS		
<input type="checkbox"/>	Unlisted conditions suspected as inherited . Describe in comments	<input type="checkbox"/>
<input type="checkbox"/>	Unlisted conditions suspected as not inherited	<input type="checkbox"/>
NORMAL		

Comments

OU - mild medial lower eyelid and moderate macroblepharon (breed related)